



HAMS

Evidence Based
ISO 9001:2015

"Providing quality & affordable healthcare"

DEPARTMENT

Name: Angel Thapa

Hos no: 220208735

USG

Findings:

Liver: Liver is normal in size and parenchymal echotexture. No intrahepatic bile ducts are dilated.

Gall Bladder: S/P cholecystectomy.

Common bile duct: Normal.

Pancreas: Visualized part is normal. Pancreatic duct is not dilated.

Spleen: Normal in size and echotexture.

Kidneys: Right - 9.2 cm
Both kidneys are normal in size and maintained. No SOL or calculi.

No free fluid or enlarged lymph nodes.

Urinary bladder: Urinary bladder is normal in size and no calculus seen.

Uterus: Anteverted, and normal in size. Endometrial thickness is 1.06 cm.

B/L Adnexa: Unremarkable. No free fluid is noted in POD.

IMPRESSION:

- S/P cholecystectomy. No significant collection in GB fossa.
- Rest normal scan



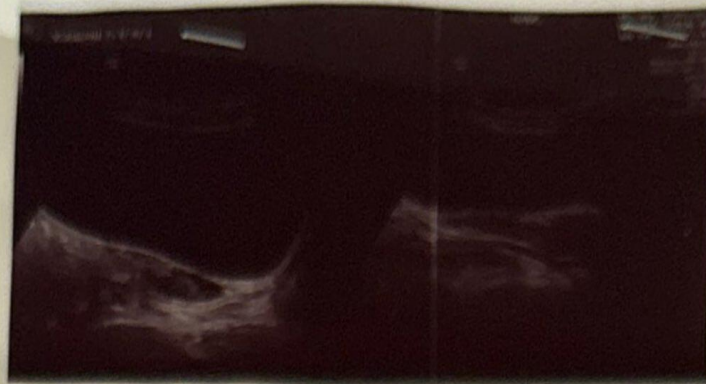

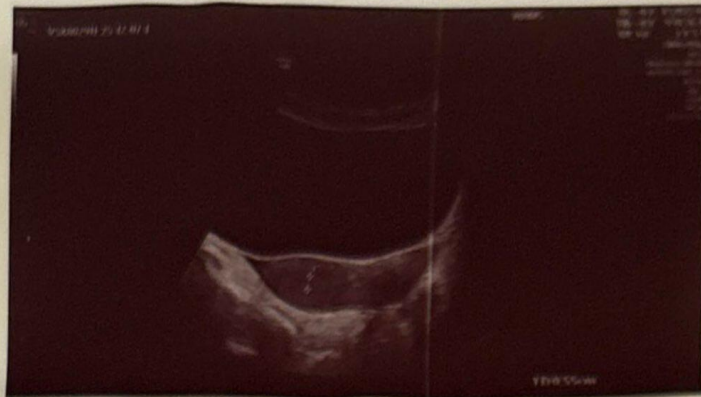

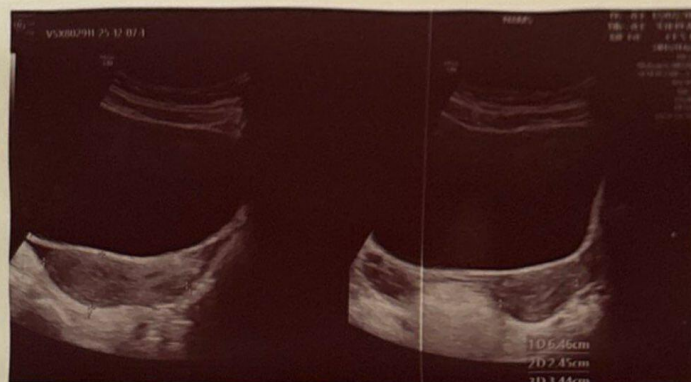

Dr. Ujjwal Bhattarai
MD Radio-diagnosis

Dr. Suraj Thapaliya
MD Radio-diagnosis

Dr. Pradeep Baral
FCPS Radio-diagnosis

Dr. Arati Thapa
MD Radio-diagnosis

Dr. Shraddha Baniya
MD Radio-diagnosis

Dr. Sujata Panta
MD Radio-diagnosis

Fellowship in women's imaging

This report is a subjective opinion based only on the objective imaging findings and should be correlated with clinical, microbiological and other parameters before it can be used for management. Typographical errors may occur if found please return it for correction.